Articulaciones de la columna vertebral



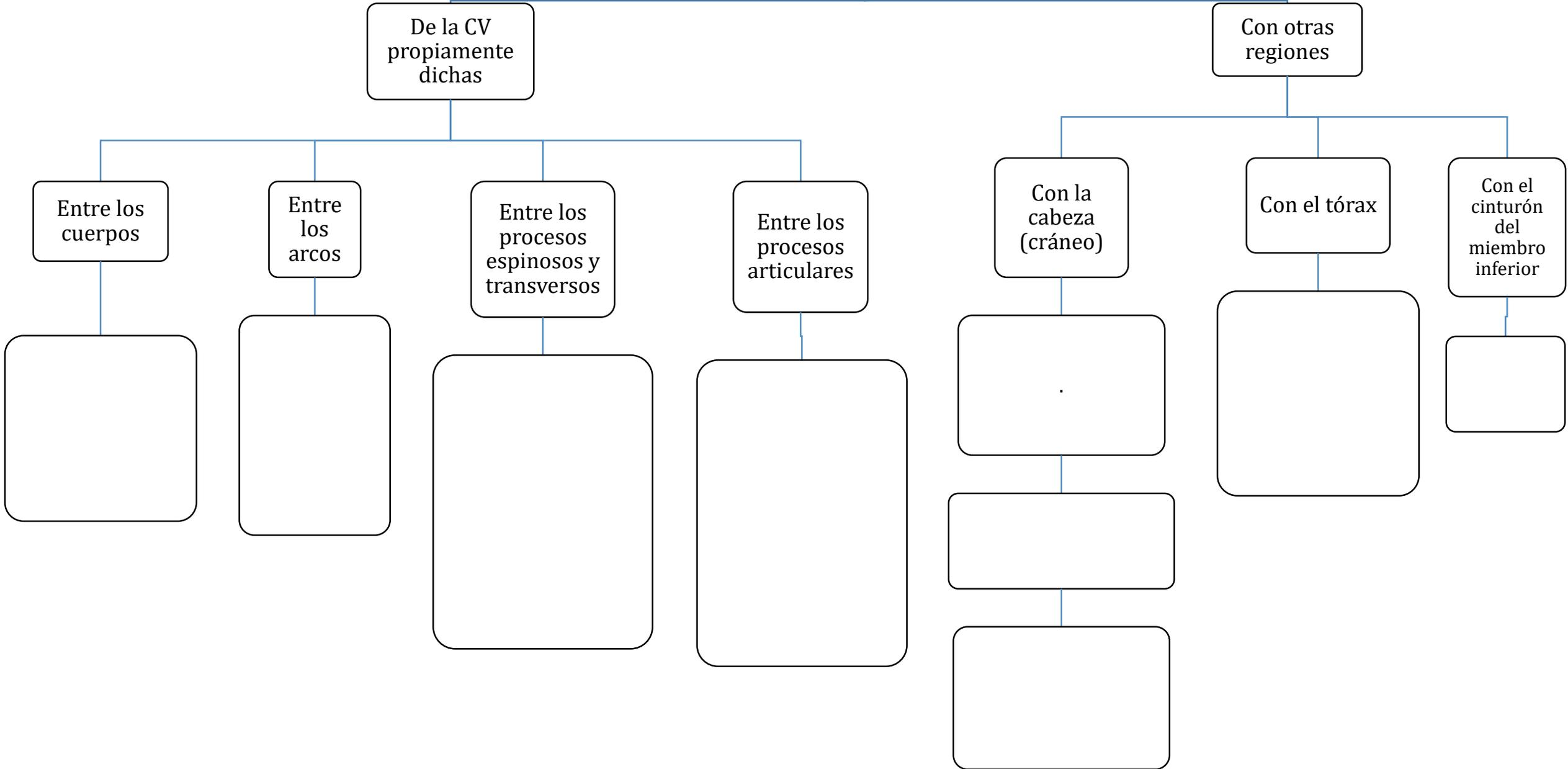

Articulaciones de la columna vertebral



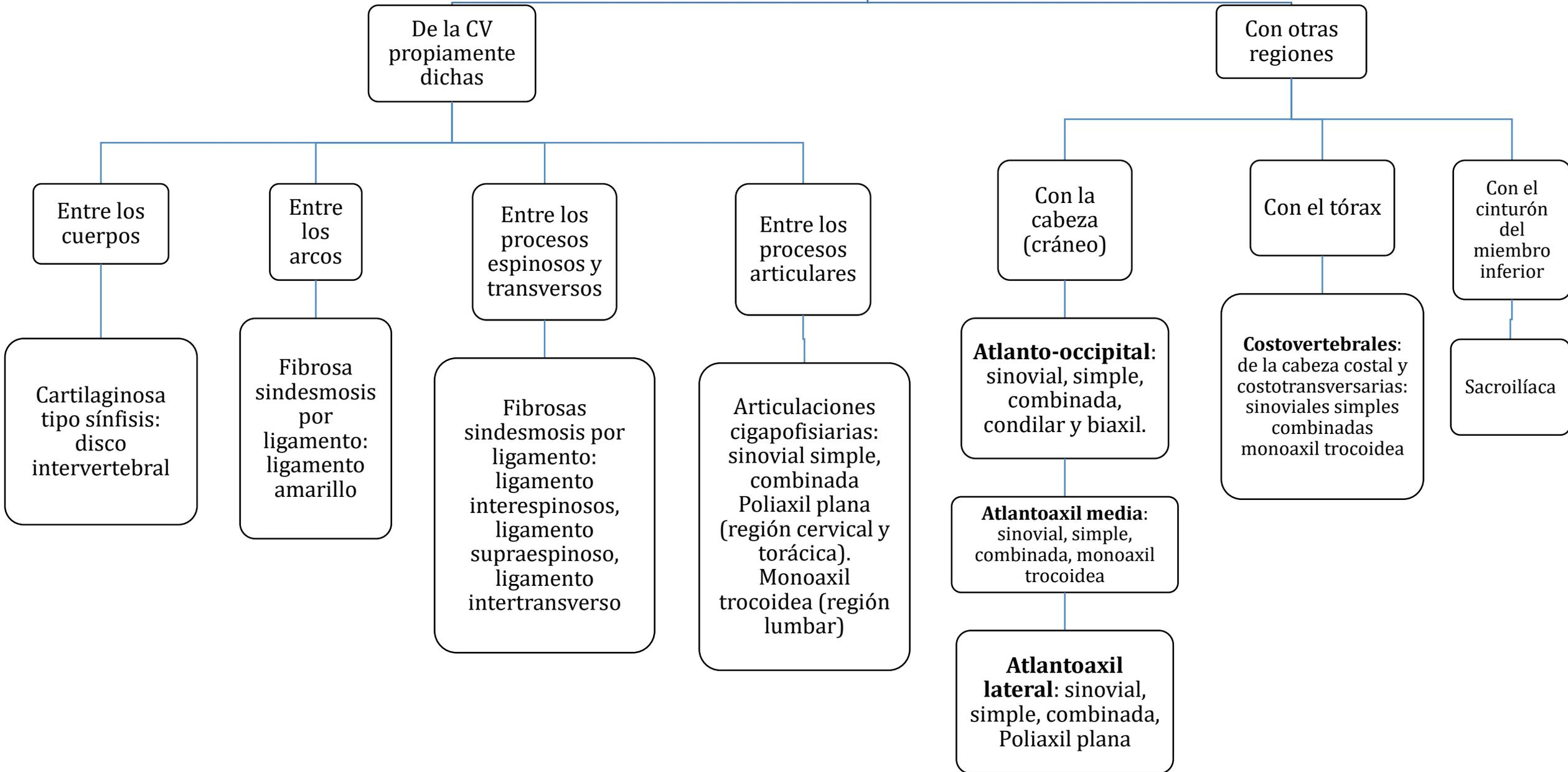

Articulaciones del tórax



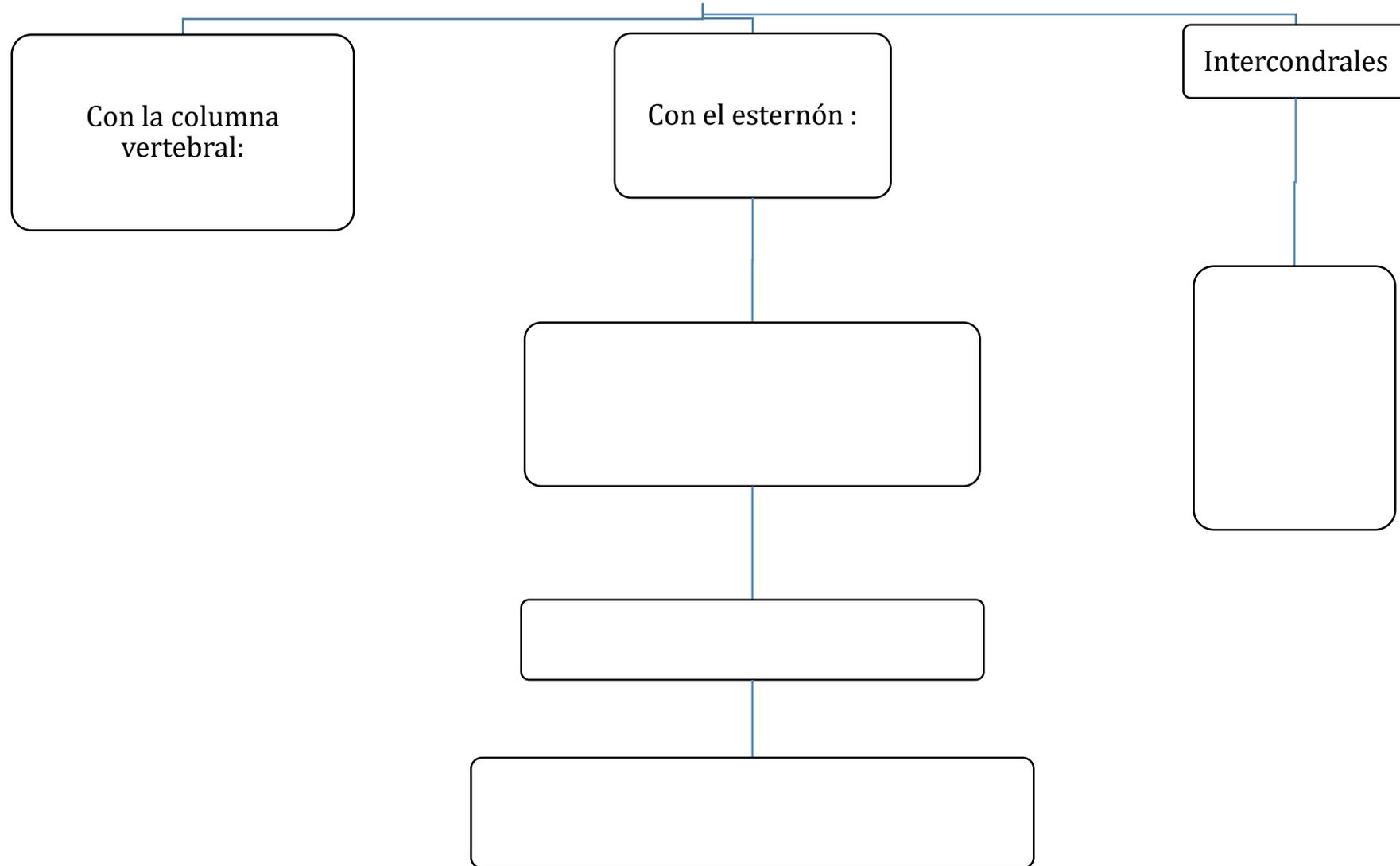

Articulaciones del tórax

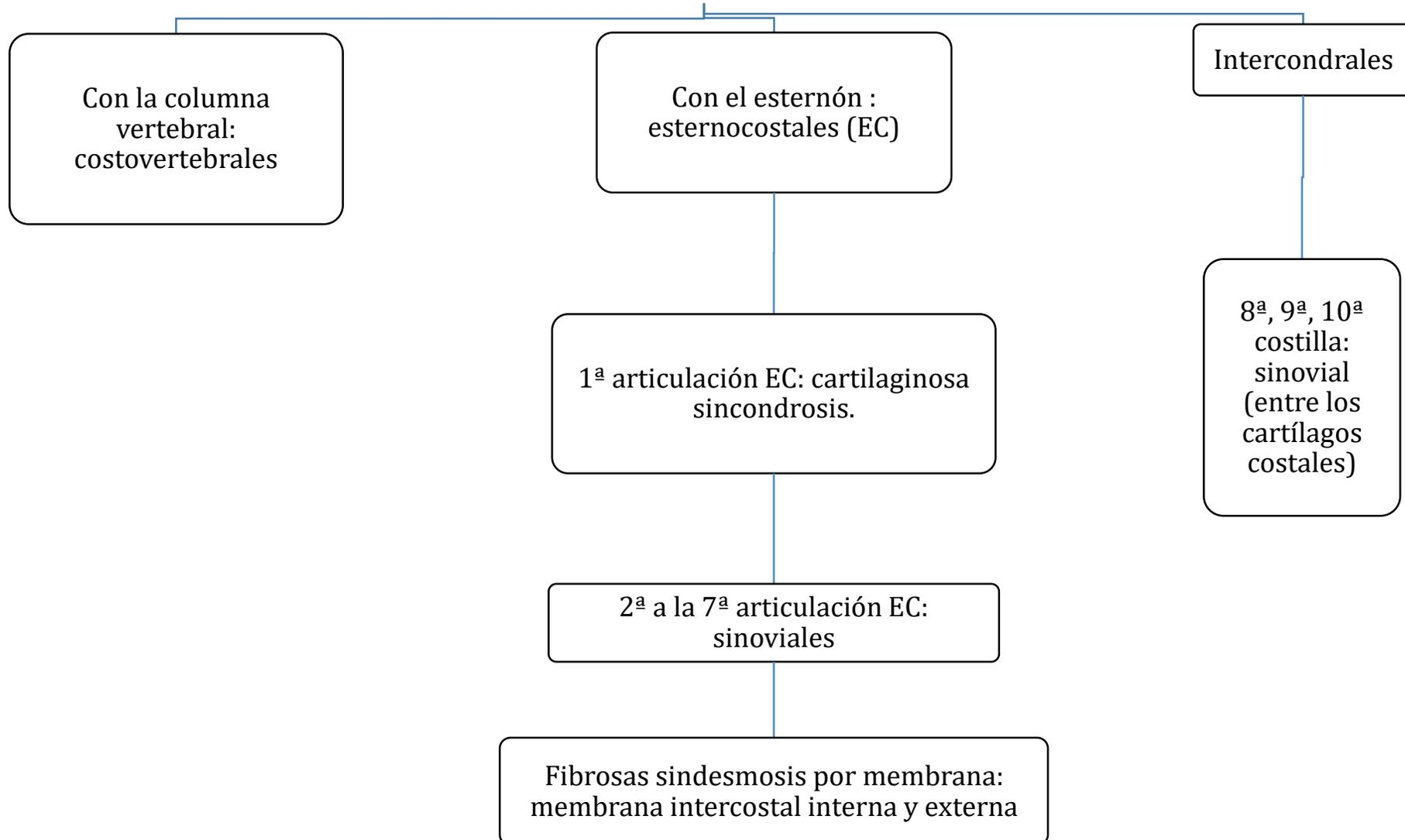

Columna vertebral en su conjunto

Curvaturas de la
vista lateral

Lordosis:

Cifosis:



Columna vertebral en su conjunto



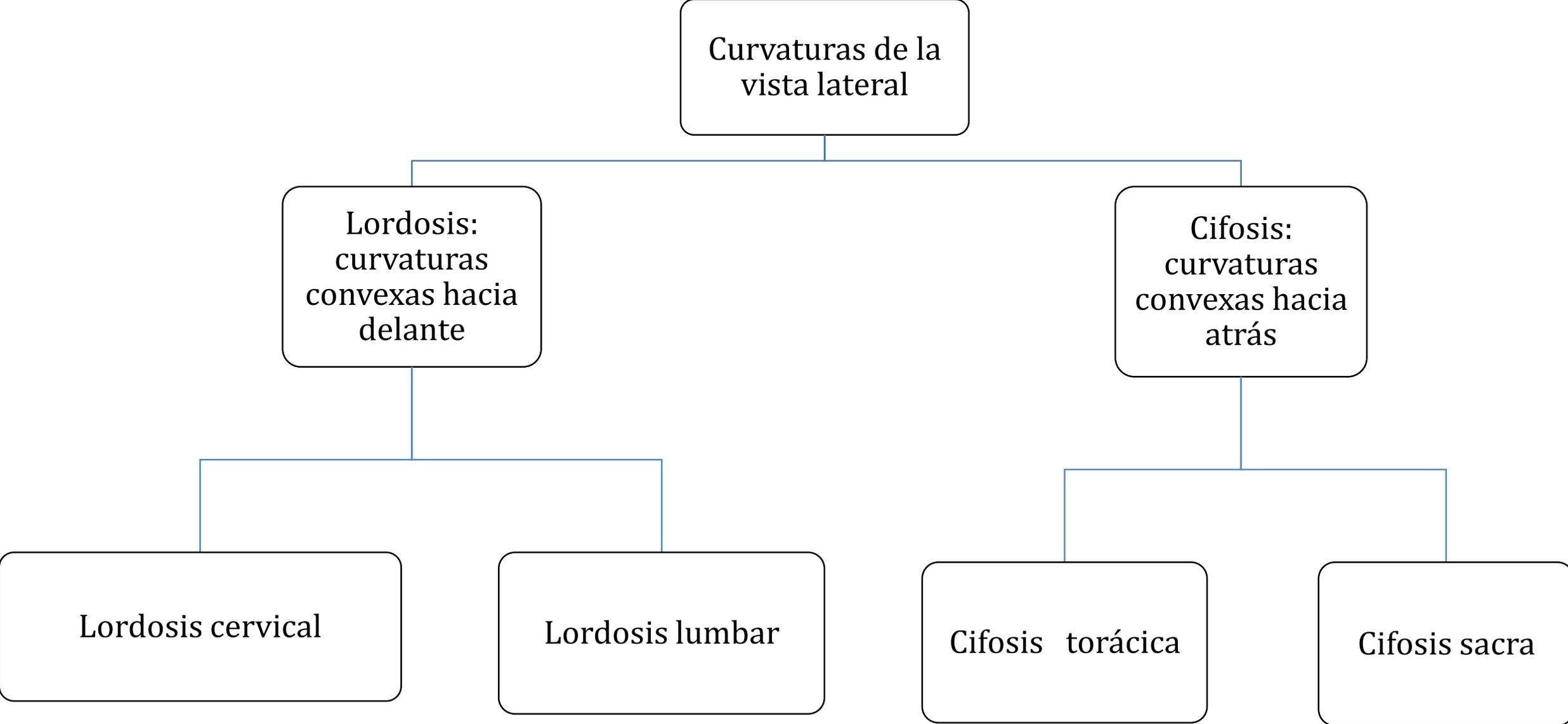

Tórax en su conjunto



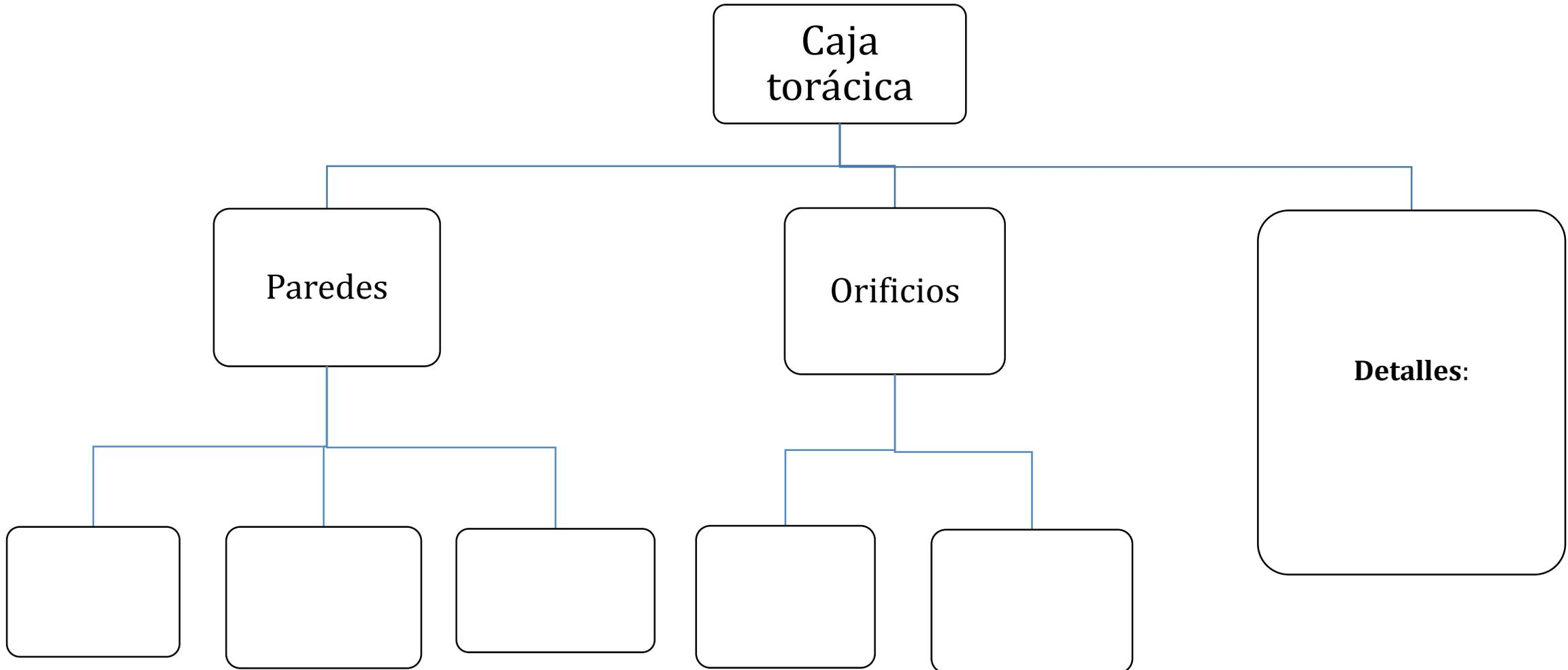

Tórax en su conjunto

