Huesos del miembro superior

Cinturón del MS



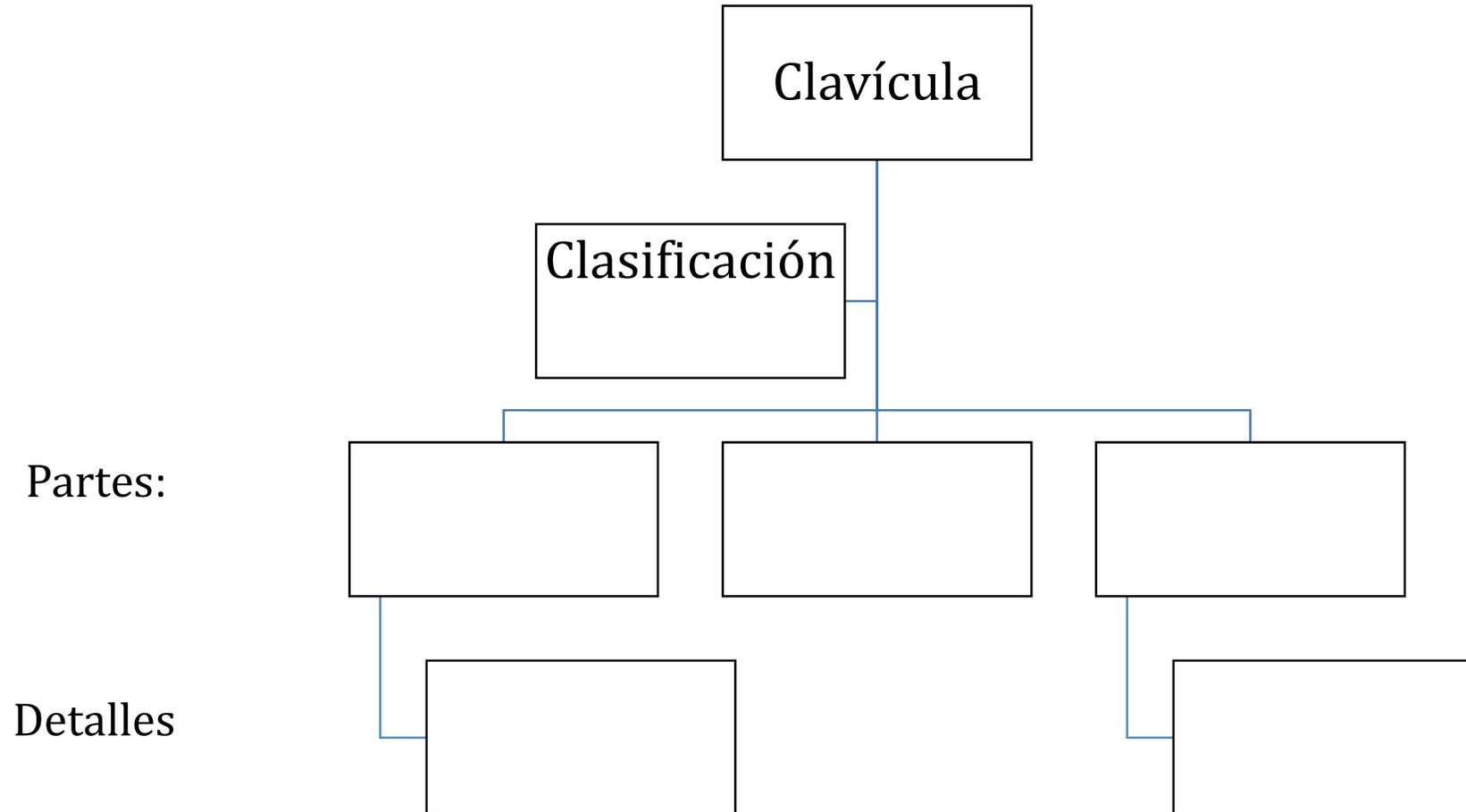

Cinturón del MS



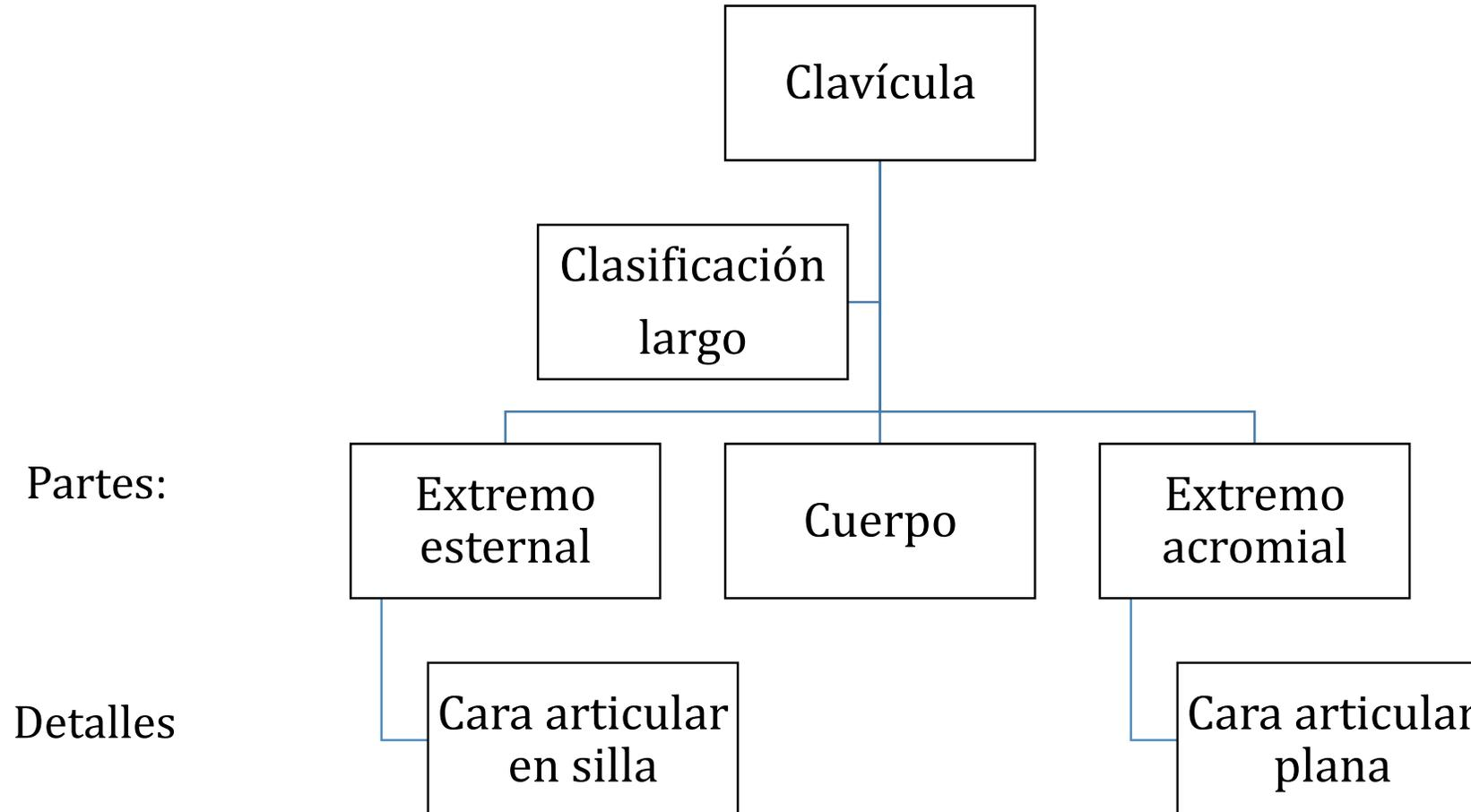

Cinturón del MS



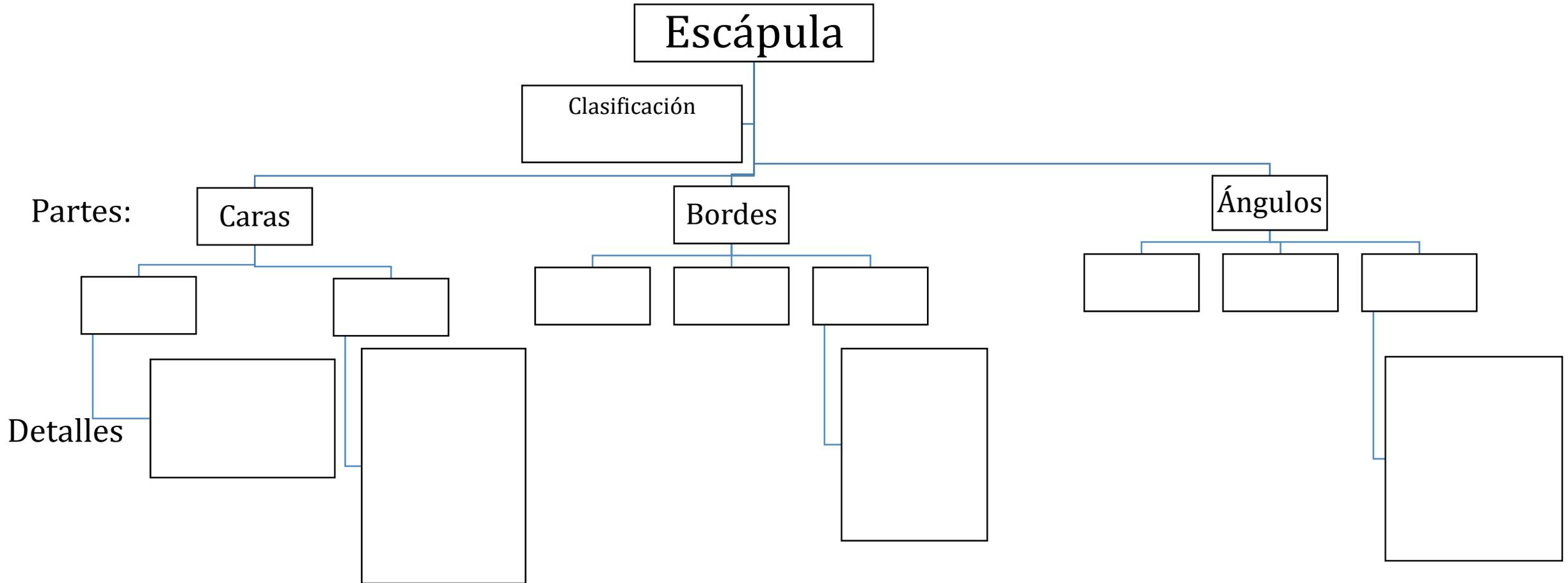

Cinturón del MS



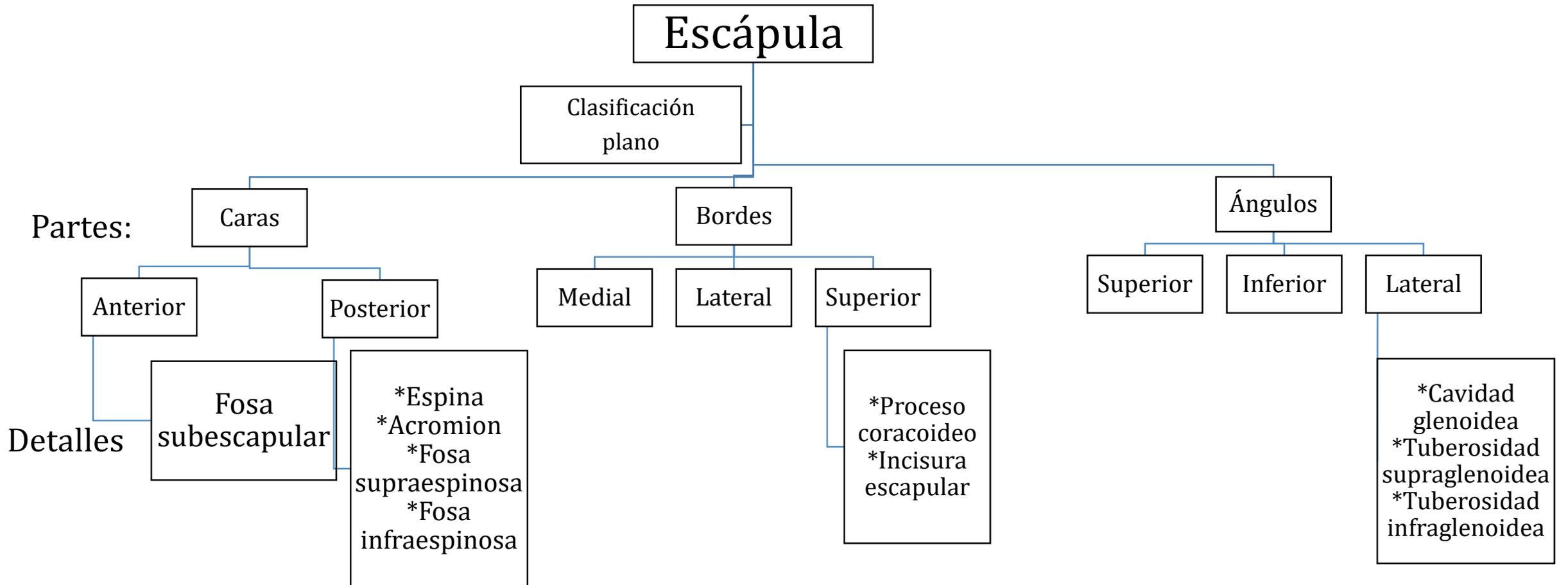

Porción libre del MS: Brazo



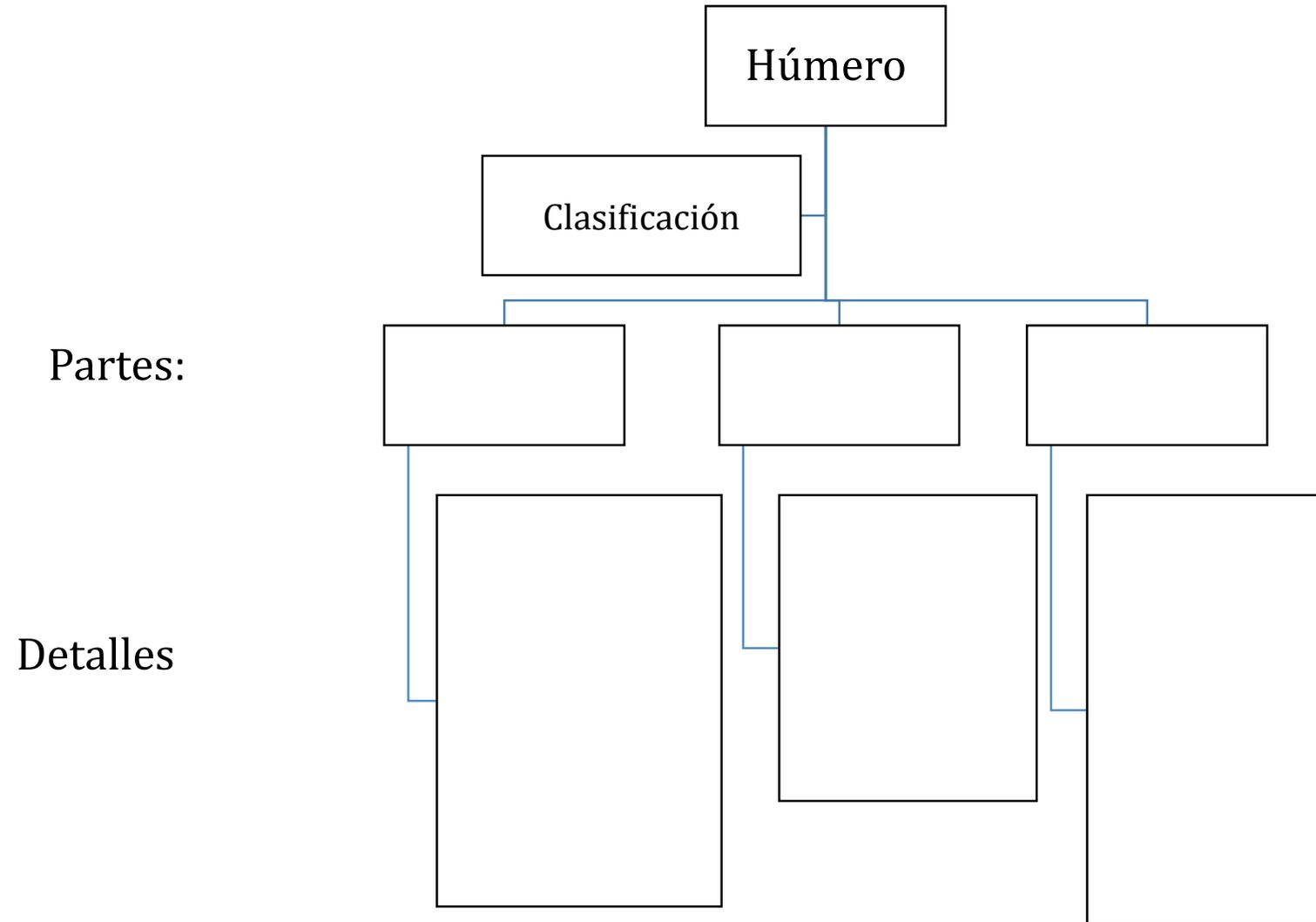

Porción libre del MS: Brazo



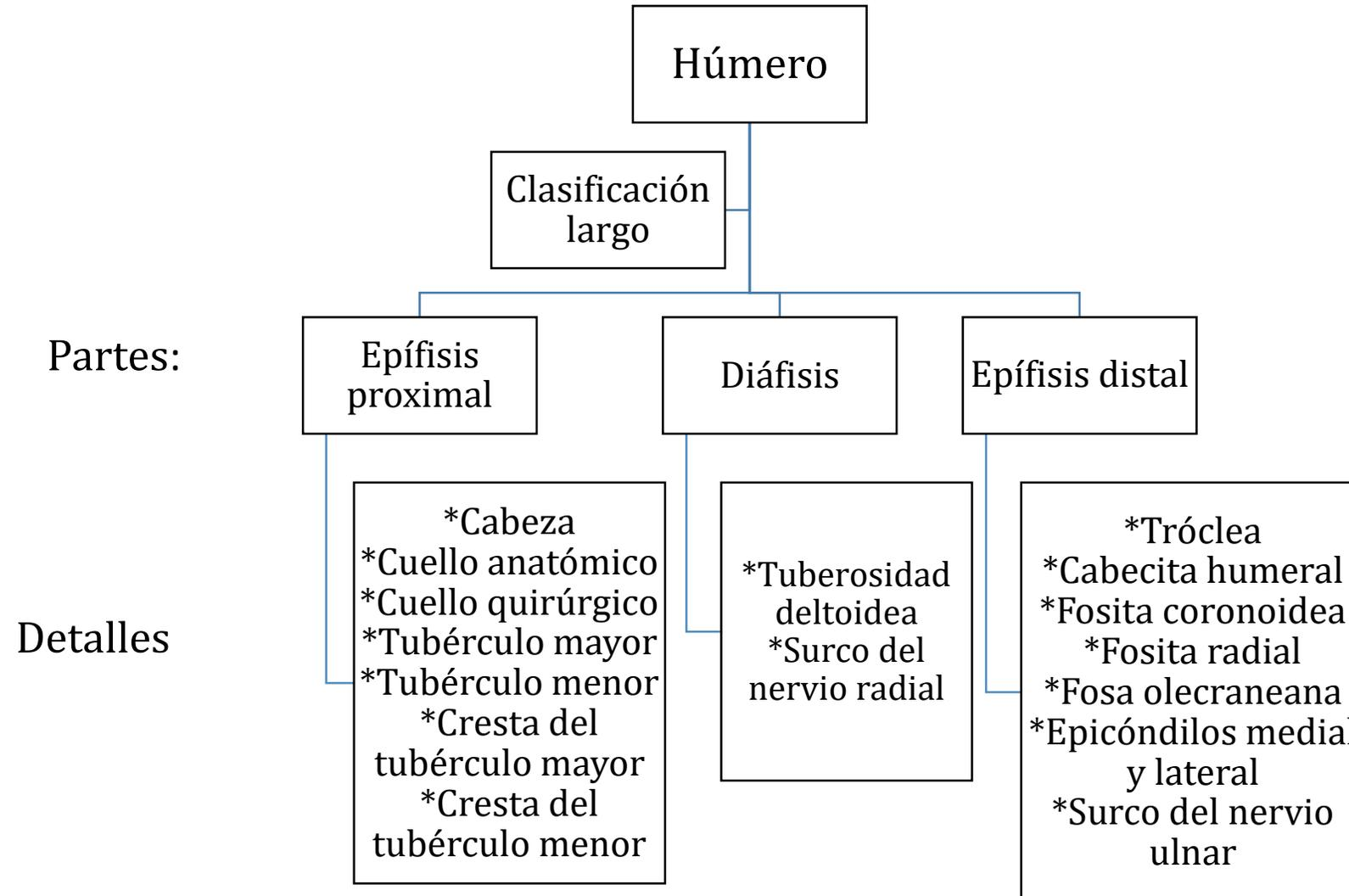

Porción libre del MS: Antebrazo (medial)



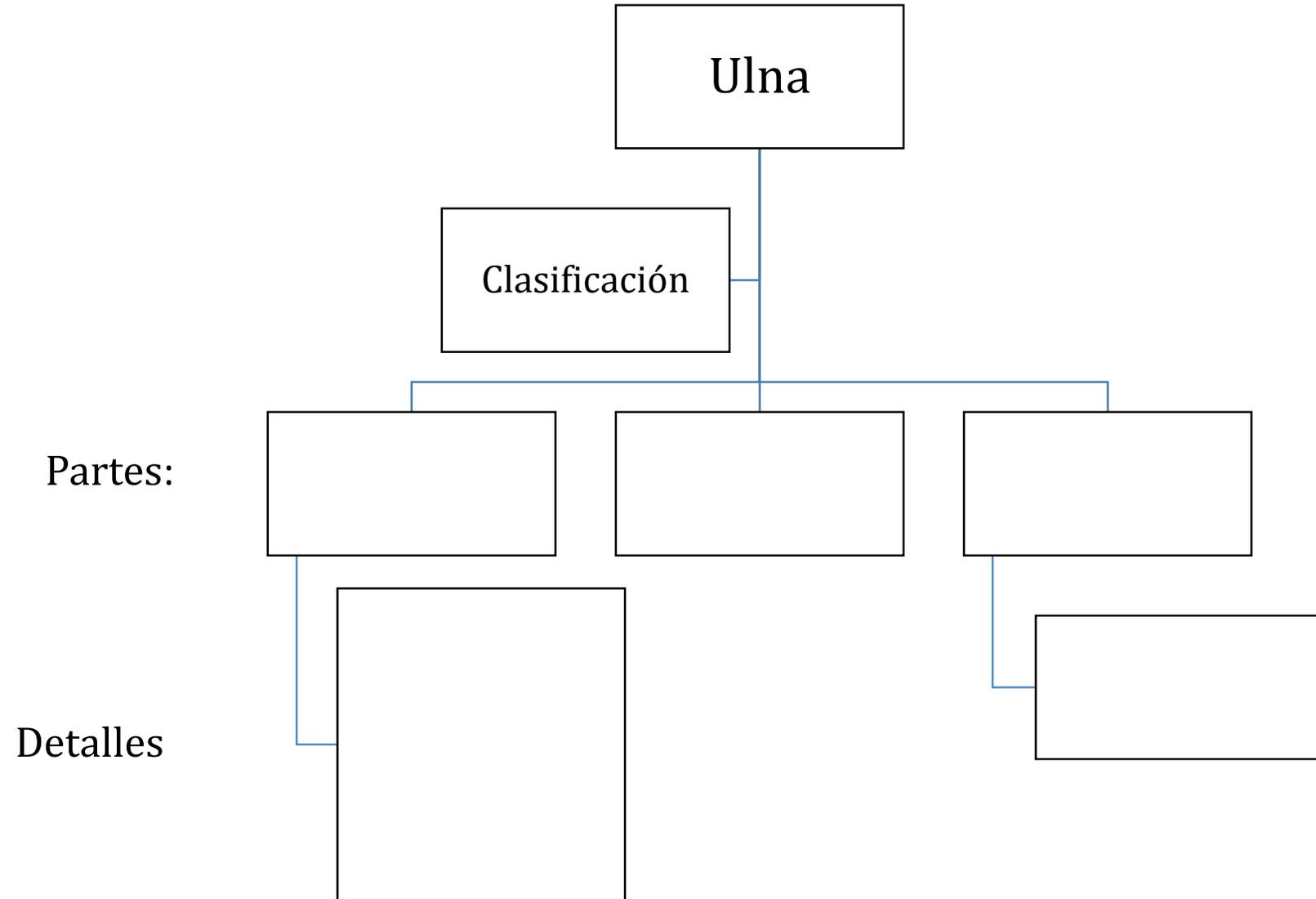

Porción libre del MS: Antebrazo (medial)



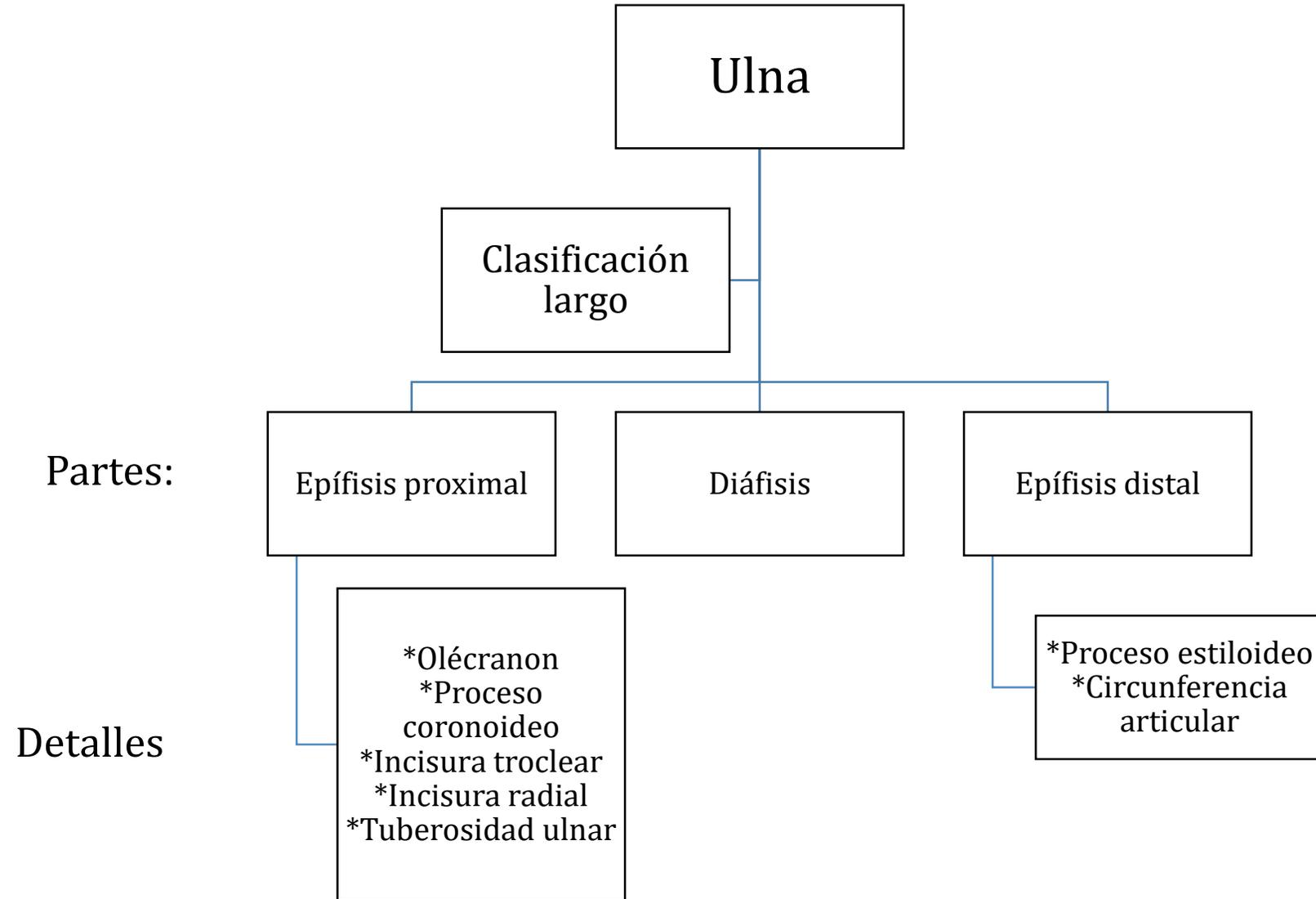

Porción libre del MS: Antebrazo (lateral)



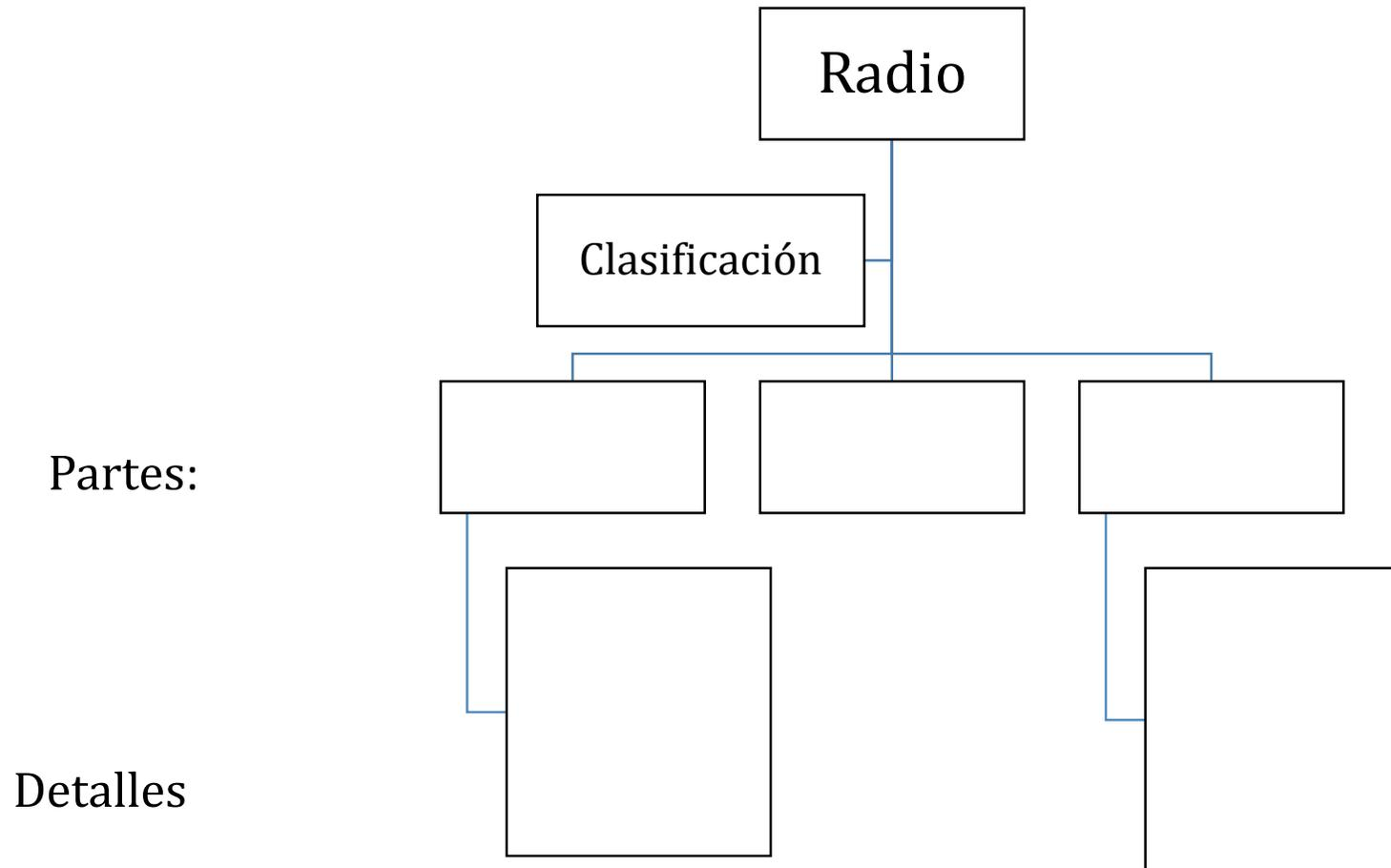

Porción libre del MS: Antebrazo (lateral)



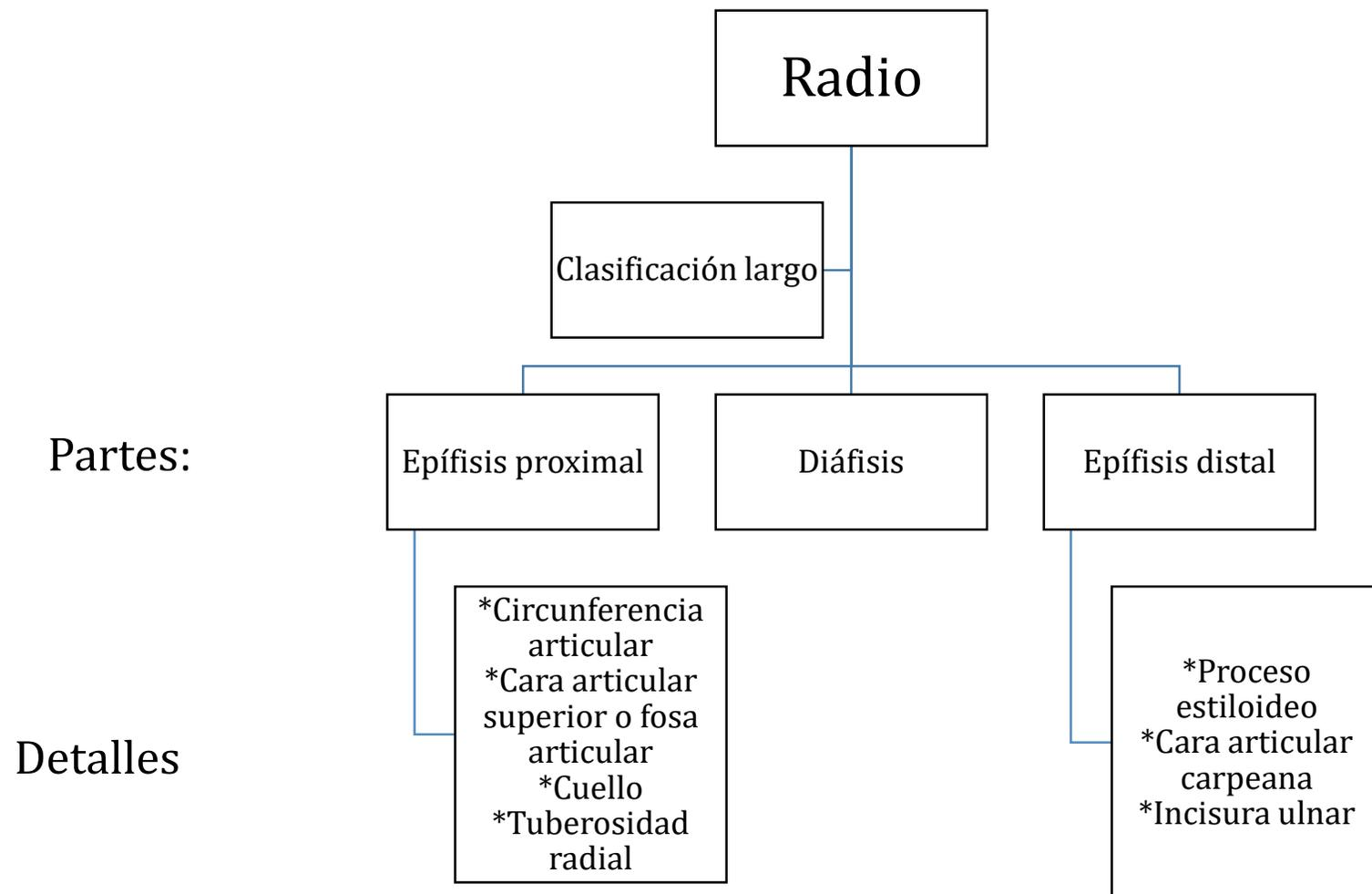

Porción libre del MS: Mano



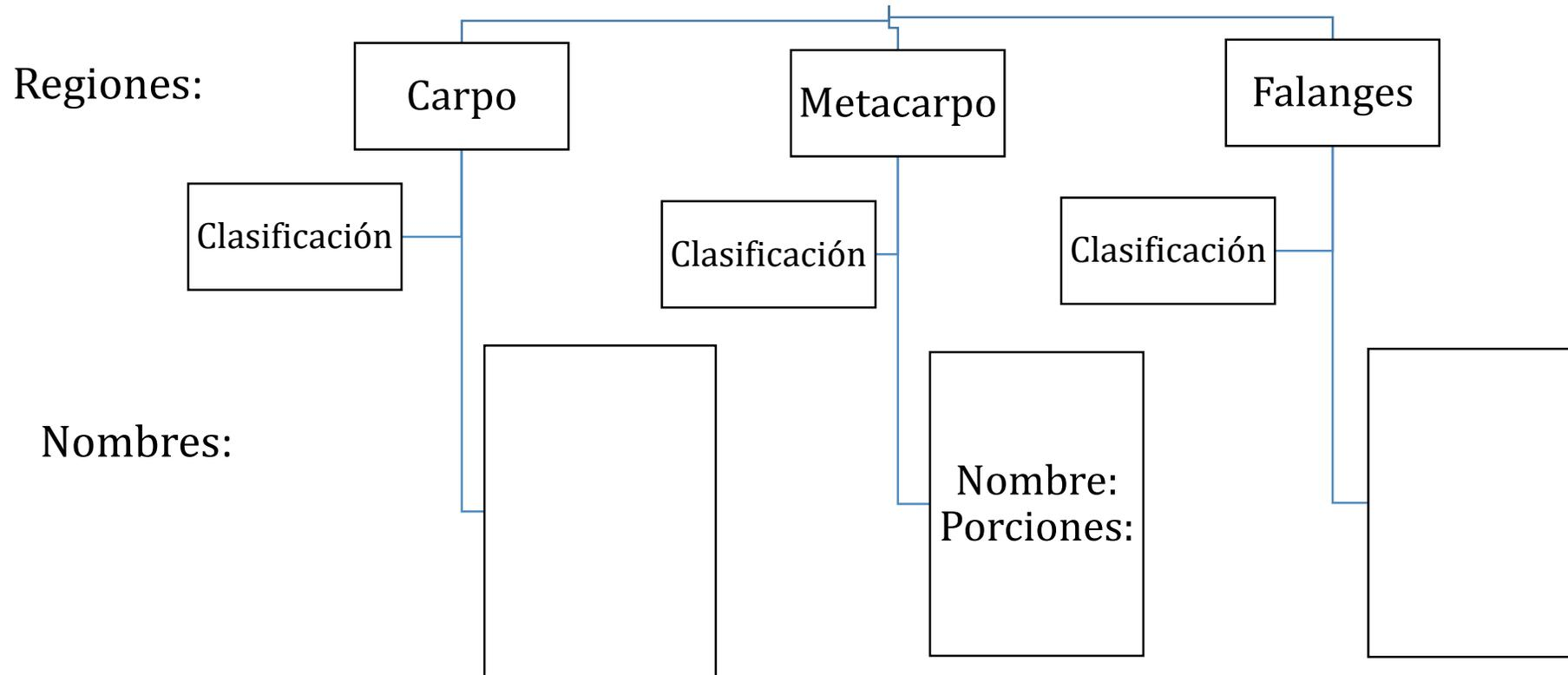

Porción libre del MS: Mano



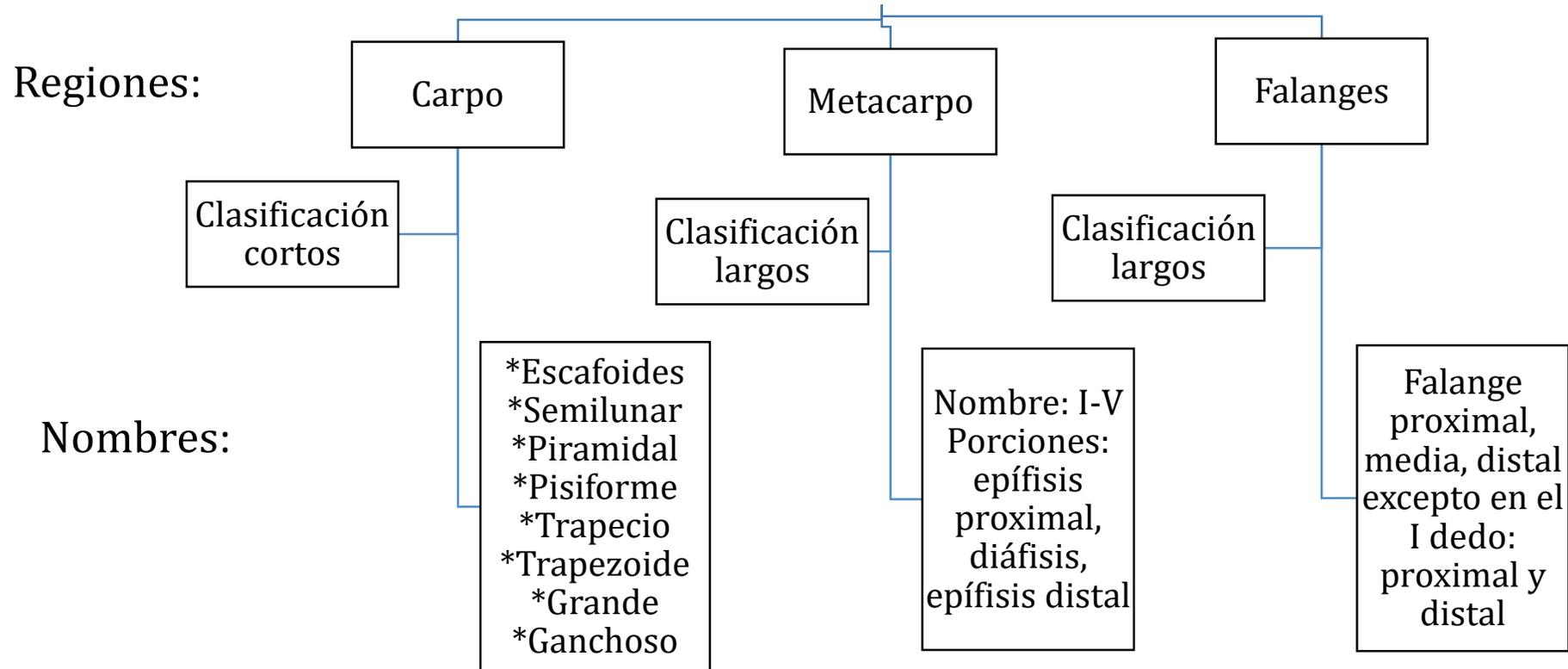

Huesos del miembro inferior

Cinturón del MI

Coxal o Ilíaco

Clasificación

Partes:

Caras

Bordes

Ángulos

Detalles

[Empty box]

Huesos del miembro inferior

Cinturón del MI



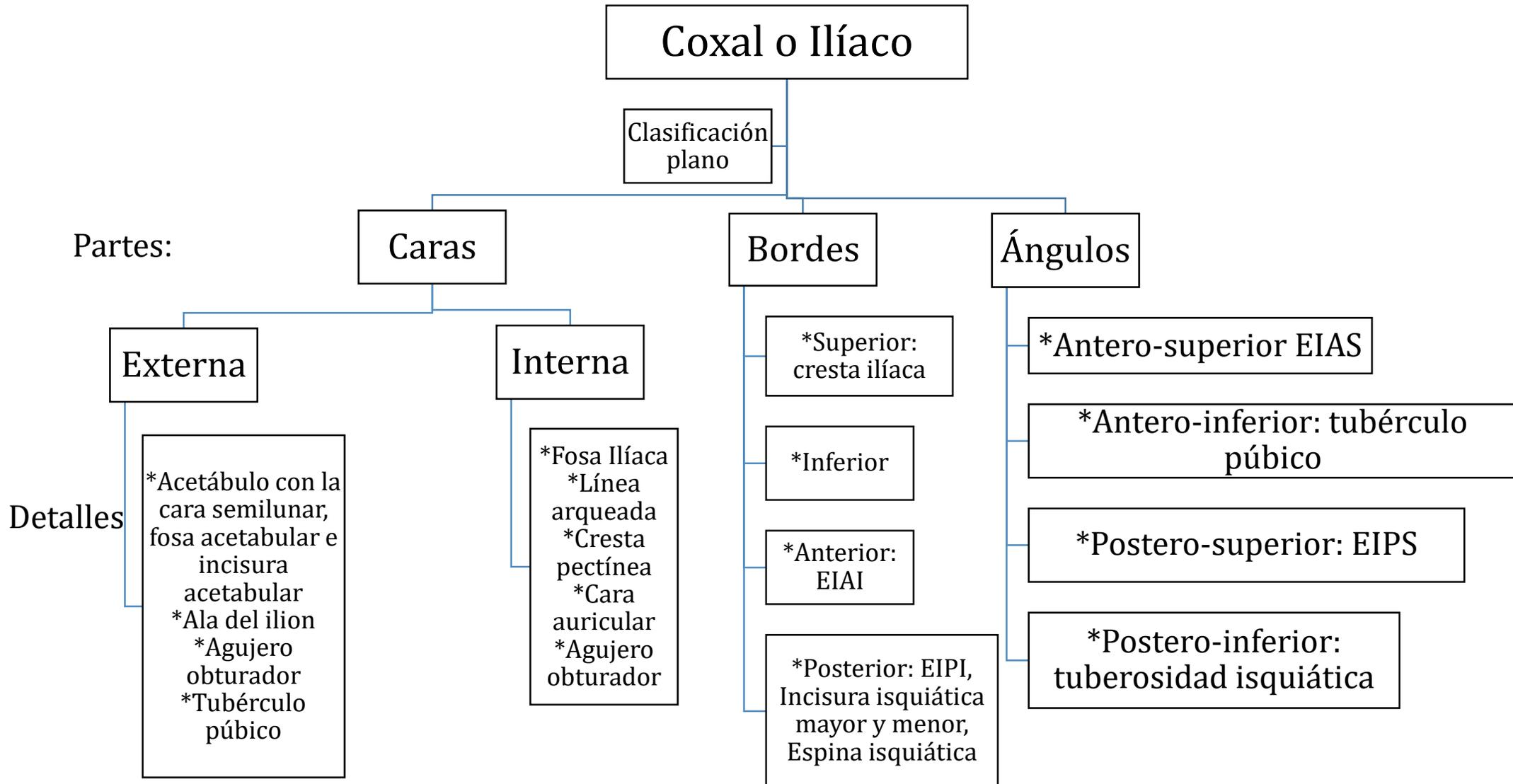

Porción libre del MI: Muslo



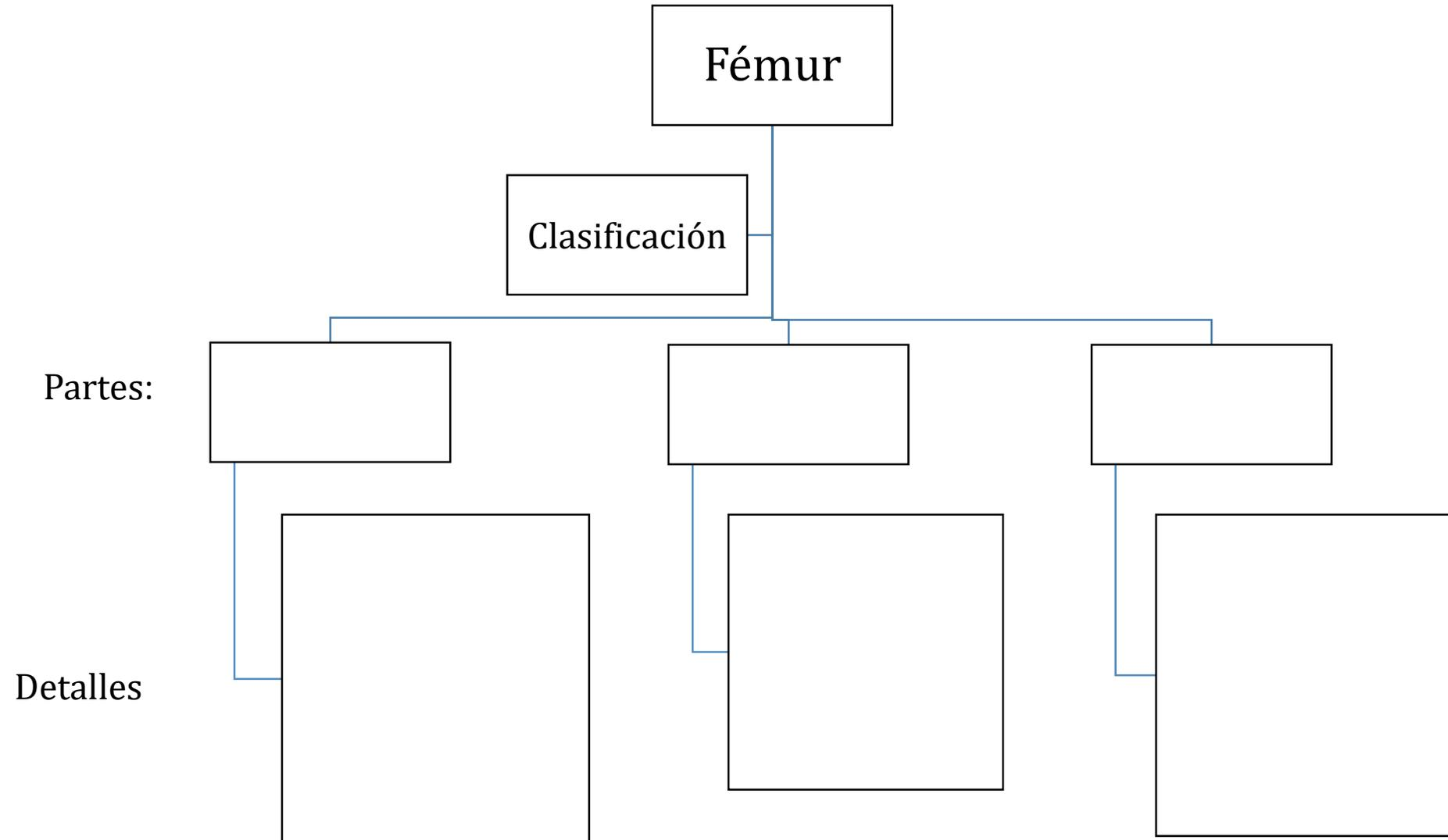

Porción libre del MI: Muslo



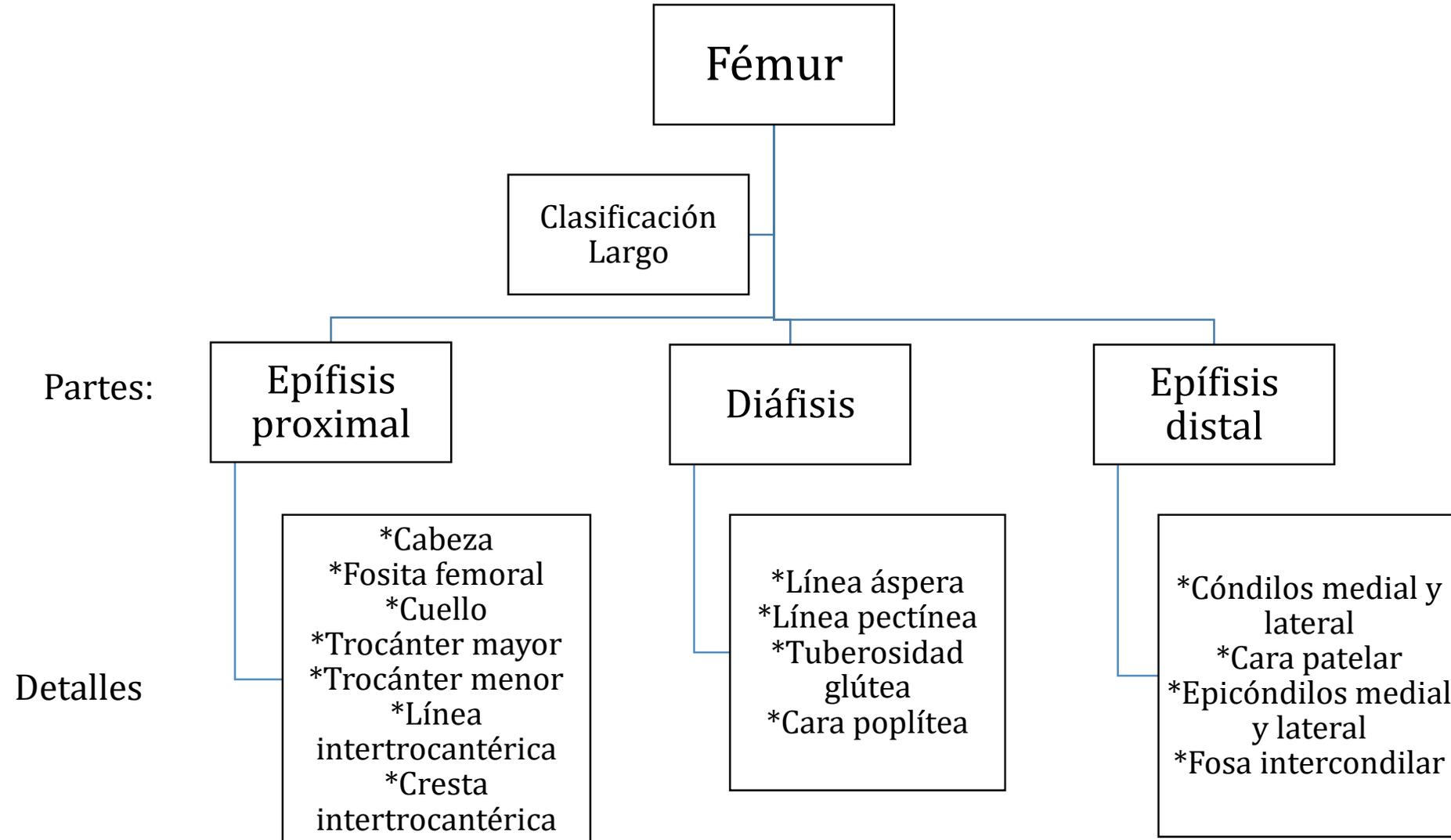

Porción libre del MI: Pierna (medial)



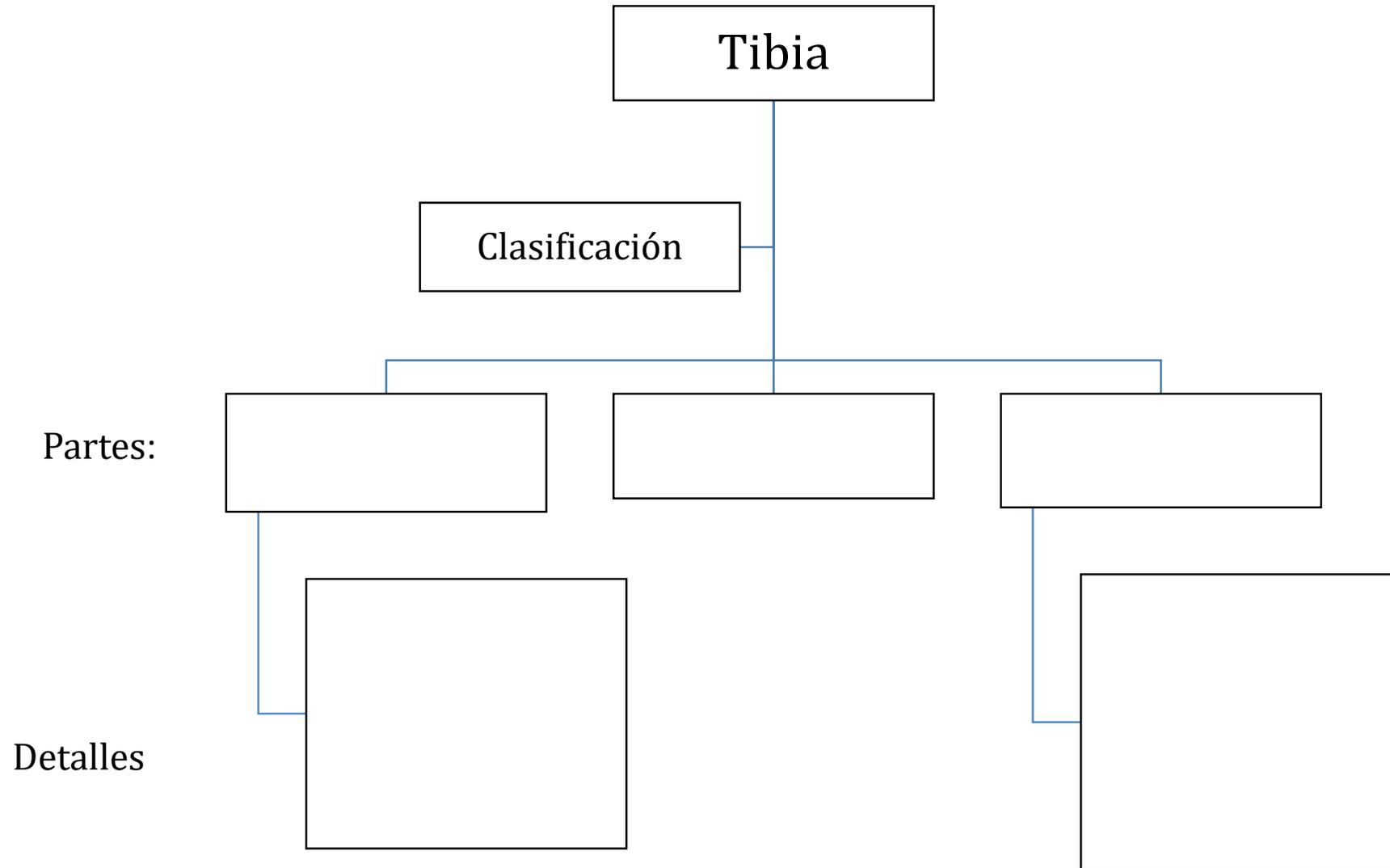

Porción libre del MI: Pierna (medial)



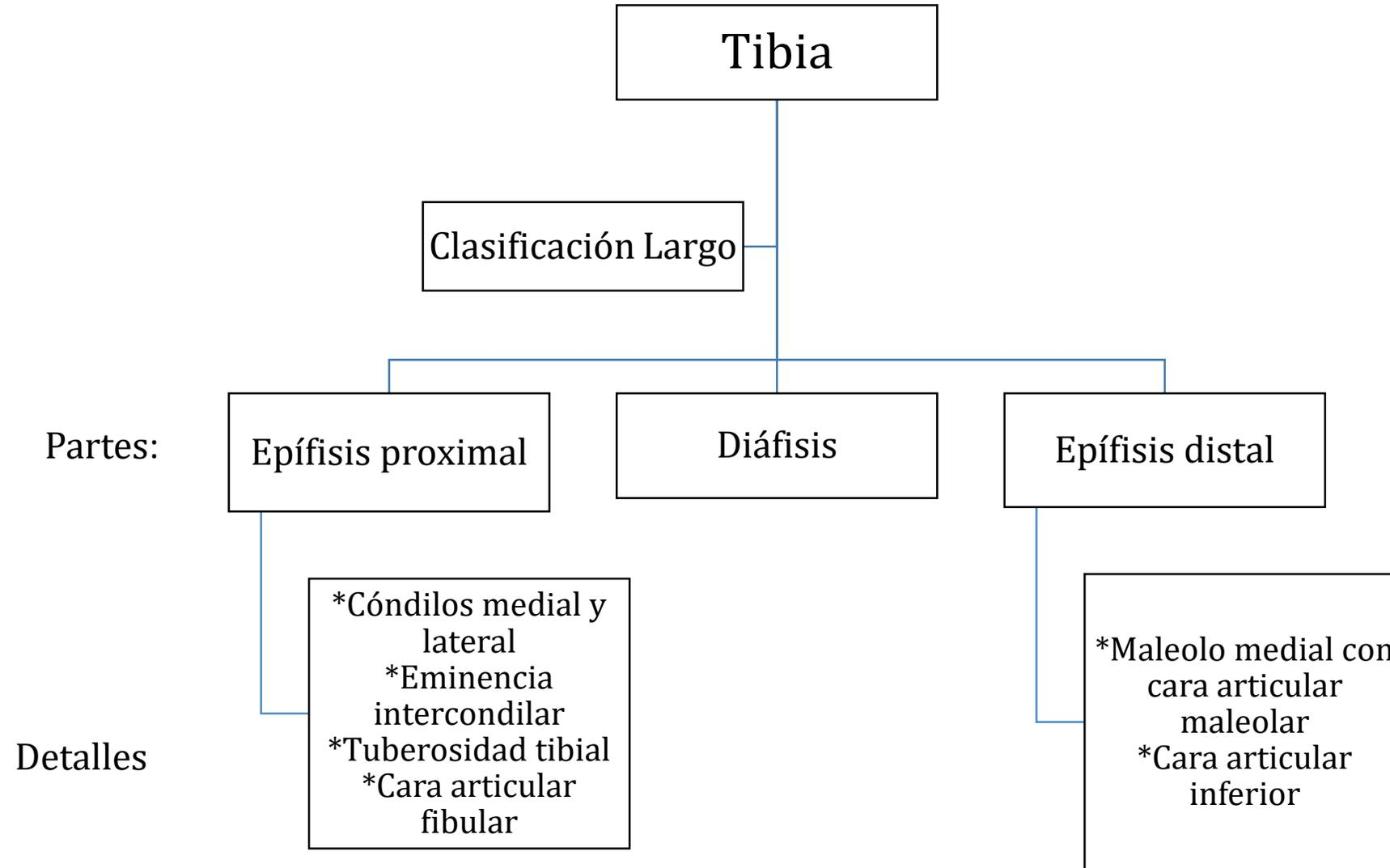

Porción libre del MI: Pierna (lateral)



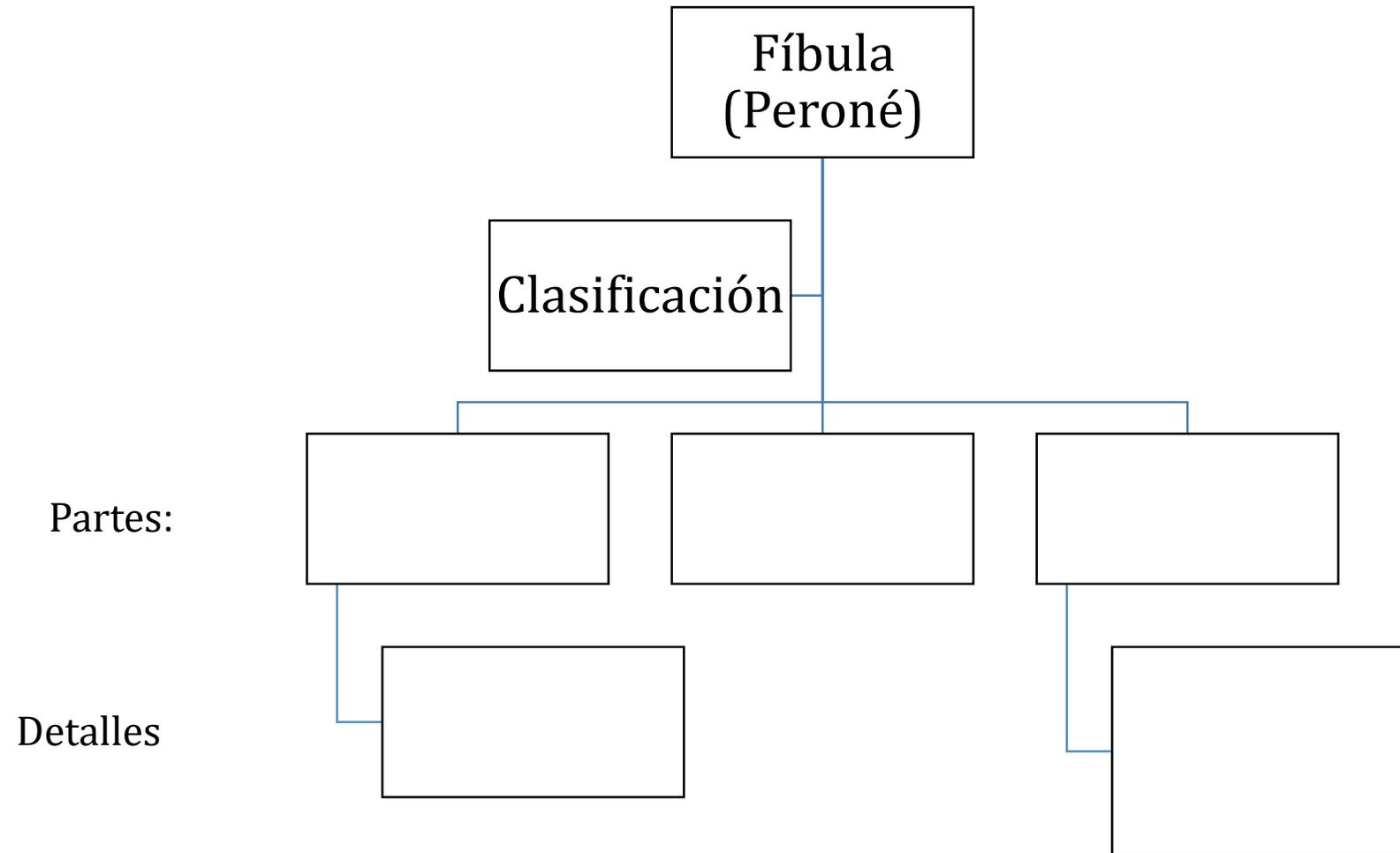

Porción libre del MI: Pierna (lateral)



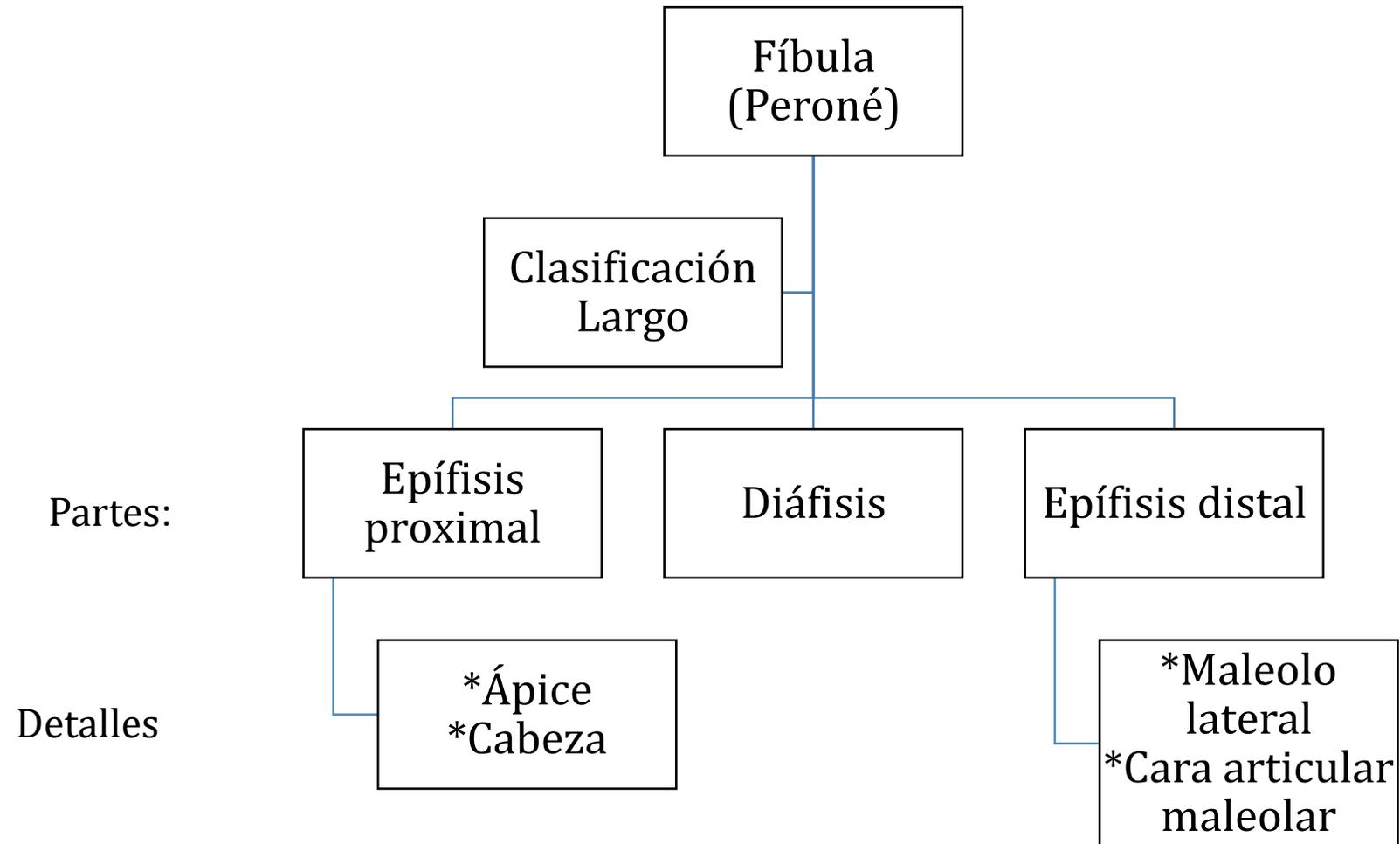

Porción libre del MI: Pie



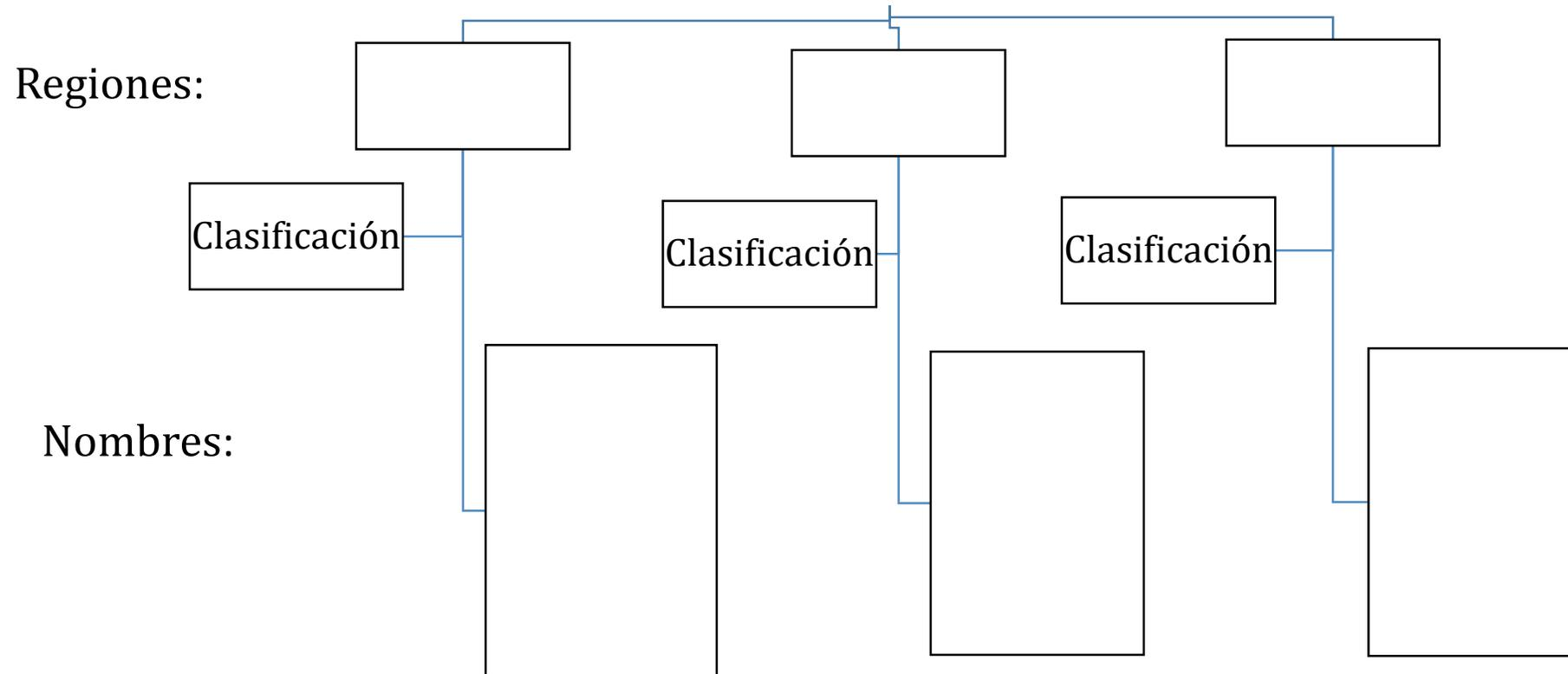

Porción libre del MI: Pie

